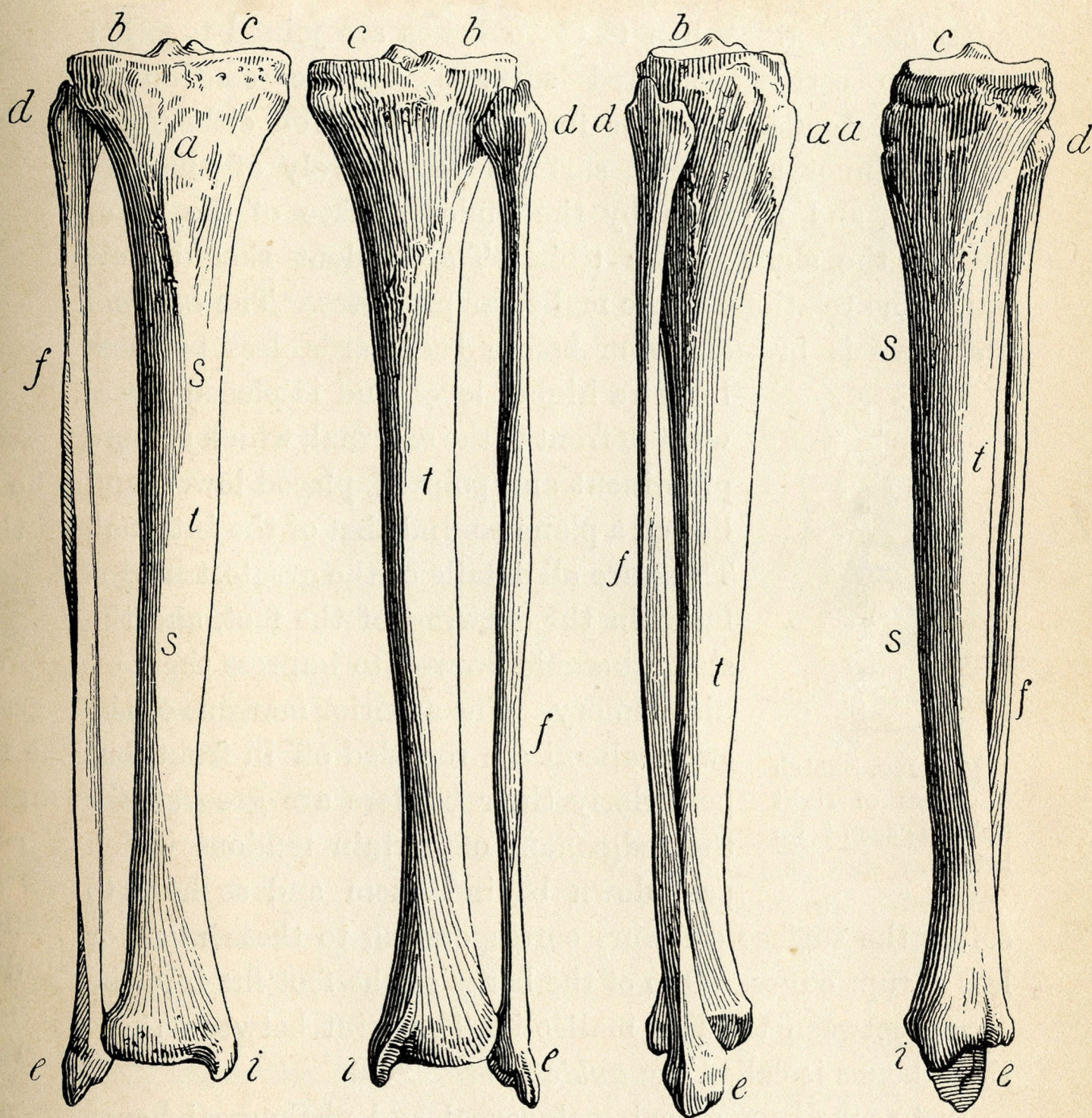




Right tibia and fibula articulated.

FIG. 168. Front view

FIG. 169. Back view

FIG. 170. Outer view

FIG. 171. Inner view

- t.* Tibia, inner bone of leg.
- a.* Tubercle of tibia, to which ligament of patella is attached.
- b.* External tuberosity.
- c.* Internal tuberosity.

- d.* Head of fibula.
- e.* External malleolus (fibula).
- f.* Fibula.
- i.* Internal malleolus (tibia).
- ss.* Crest or shin.