

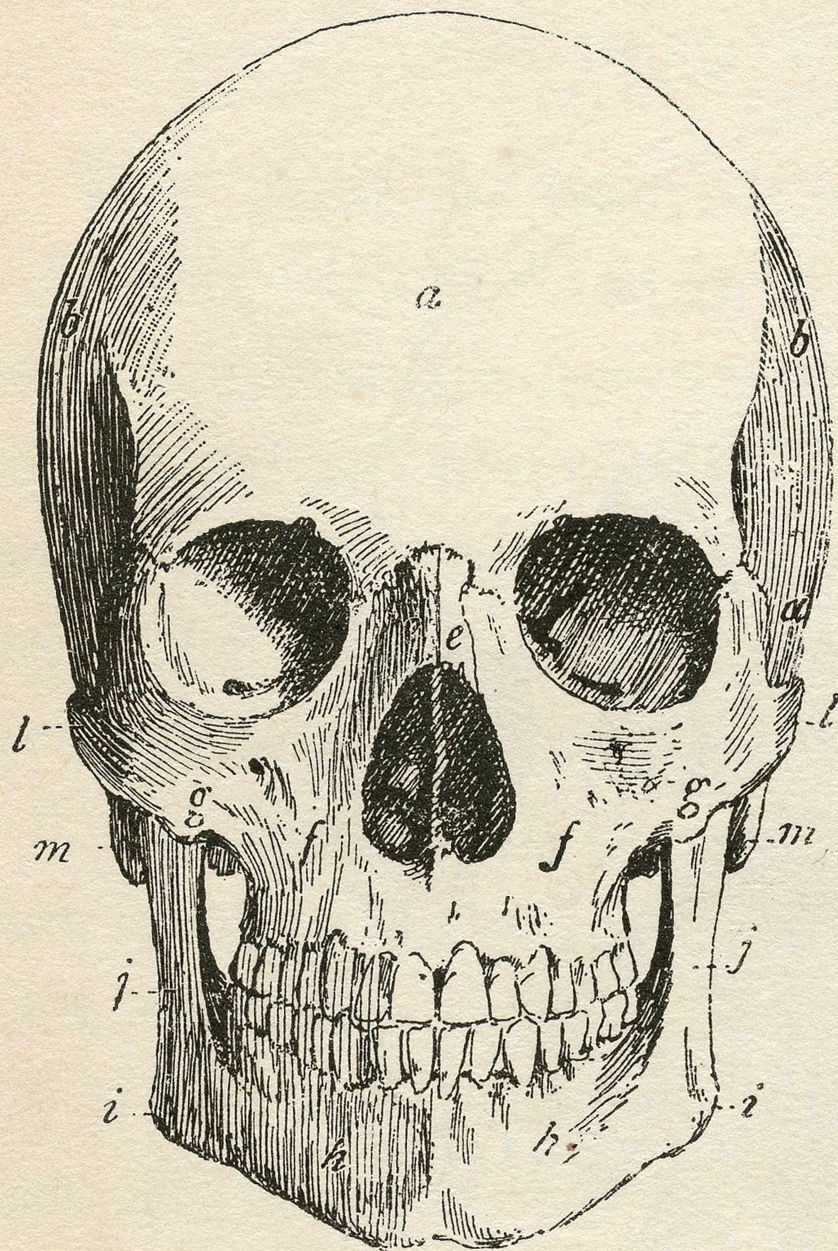


FIG. 195 Male skull. Front view

- a.* Frontal bone.
- b.* Parietal bones.
- d.* Temporal bones.
- e.* Nasal bones.
- f* Upper jaw-bones.
- g.* Malar or cheek-bones.
- h.* Mandible or lower jaw.
- i.* Angles of lower jaw.
- j.* Rami of lower jaw.
- l.* Zygomatic arches.
- m.* Mastoid processes of temporal bones.